# RESEARCH ARTICLE

# Hemodynamic and Arterial Blood Gas Parameters during Cemented Hip Hemiarthroplasty in Elderly Patients

Mehran Soleimanha, MD; Abbas Sedighinejad, MD; Mohammad Haghighi, MD; Bahram Naderi Nabi, MD; Ahmad Reza Mirbolook, MD; Mohsen Mardani-Kivi, MD

Research performed at Guilan University of Medical Science, Rasht, Iran

Received: 24 April 2014 Accepted: 20 July 2014

### **Abstract**

**Background:** Patients undergoing cemented hip hemiarthroplasty may develop bone cement implantation syndrome (BCIS) which is a leading cause of intraoperative complications. The purpose of this study was to evaluate cardiovascular changes during cemented hip hemiarthroplasty in elderly patients.

**Methods:** Cemented hip hemiarthroplasty was performed on 72 patients with femoral neck fracture. All patients were catheterized with a radial artery catheter to assess mean arterial pressure (MAP) and arterial blood gas (ABG) in these time points: just before cementation, just after cementation (0<sup>th</sup>), 5 min (5<sup>th</sup>) and 10 min (10<sup>th</sup>) after cementation, and at the end of surgery (END). Also, systolic and diastolic blood pressure (SBP & DBP), heart rate and any arrhythmia or cardiac arrest was evaluated.

**Results:** Seventy-two patients (33 females, 39 males; mean age: 66.8±7 years) were evaluated. All parameters changed during cementation with a significant drop in MAP, SBP, and DBP immediately after cementation and pH and base excess decreased significantly (*P*<0.001) with no changes in O2 saturation. Mean heart rate rose until the 5<sup>th</sup> and then decreased dramatically with no bradycardia presentation. During cementation, 12 patients showed arrhythmia, but no cardiac-arrest was observed.

**Conclusions:** Under strict observation of a anesthesiology care team, hemiarthroplasty can be a safe method for femoral neck fracture in elderly osteoporotic patients without severe cardiopulmonary compromise.

Key words: ABG, Bone cement, Hemiarthroplasty, Hemodynamics, Mean arterial pressure

## Introduction

The incidence of femoral neck fractures increases with age and the treatment of choice is cemented hip hemiarthroplasty (1). Bone cement functions as a supportive material that forms a mechanical bond between the cement, bone, and prosthesis (2). When hardened, bone cement forms a buffer between the bone and the prosthesis, which evenly distributes weight and other stresses that impinge on the prosthesis and bone (3)

Patients undergoing this method may develop bone cement implantation syndrome (BCIS), a leading cause of intraoperative morbidity and mortality (4). This syndrome is characterized by hypotension, pulmonary hypertension, increased central venous pressure, pulmonary edema, broncho-constriction, hypoxemia, low partial end tidal

**Corresponding Author:** Mohammad Haghighi, GUMS Anesthesiology Research Center, Guilan University of Medical Science, Rasht, Iran.

Email: manesthesist@yahoo.com

carbon-dioxide, cardiac dysrhythmia or arrhythmia, cardiogenic shock, transient decrease in arterial oxygen tension, thrombocytopenia, hypothermia, cardiac arrest, and sudden death (5-9). A classification system for BCIS has been proposed according to its severity as follows: grade 1: moderate hypoxemia (Spo2<94%) or a decrease in systolic arterial pressure (SAP) >20%; grade 2: severe hypoxemia (Spo2<88%) or hypotension (decrease in SAP>40%) or unexpected loss of consciousness; and grade 3: cardiovascular collapse requiring cardiopulmonary resuscitation (10). There are several theories about the cause of BCIS, but the direct etiology is still unclear. Because of the high frequency of femoral neck fractures in the elderly and possible life threatening complications following BCIS we evaluated cardiovascular parameter changes during hip hemiarthroplasty. The aim of this



THE ARCHIVES OF BONE AND JOINT SURGERY. ABJS.MUMS.AC.IR Volume 2. Number 3. September 2014

ABG PARAMETERS IN HIP HEMIARTHROPLASTY

Table 1. Patients' demographic data and	intraoperative			
characteristics				
Age (year)	$66.8 \pm 7$			
Female (%)	33 (45.8 %)			
BMI (body mass index (Kg/m²))	25.92 ± 3.22			
ASA* grade I (%)	14 (19.44 %)			
ASA* grade II (%)	58 (80.56 %)			
Diabetes (%)	37 (51.38 %)			
Hypertension (%)	43 (52.79 %)			
Previous myocardial infarction (%)	5 (6.95 %)			
Previous cardiac arrhythmia (%)	2 (2.77 %)			
Incidence of arrhythmia during surgery (%)	12 (16.7 %)			
Incidence of cardiac arrest during surgery (%)	0 (0 %)			
Operative time (min)	71.3 ± 17.2			
Intraoperative fracture (%)	3 (4.16 %)			
Intraoperative blood loss (ml) 289 ± 13				
* American Society of Anesthesiologists				

study was to assess the cardiovascular index changes during cemented hip hemiarthroplasty for femoral neck fractures.

# **Materials and Methods**

This was a before and after cross-sectional study conducted on 72 patients with osteoporotic displaced femoral neck fracture (Garden III and IV), who referred to our department between January 2010 and December 2011. All of the patients were treated in our department with a cemented hip hemiarthroplasty.

The study was approved by the ethics committee of the Guilan University of Medical Sciences and informed consent was obtained from all patients at their preoperative visits.

**Exclusion criteria were as follows:** femoral neck fracture Garden I and II (undisplaced fracture), cognitive impairment, alcoholism, major medical co-morbidity, pulmonary coexisting disorders, and recipients of institutional care.

#### Management of anesthesia and surgery

The induction of anesthesia was performed using propofol  $0.5\,\text{mg/kg}$  (Fresenius Kabi Co.) and maintenance of anesthesia was performed by intravenous infusion of propofol 50-70 µg/kg, ramifentanil (0.15 µg/kg/min) (GSK- UK pharmaceutical company), and repetitive dosages of ANECUR® 25mg/2.5, (Abureihan Co.). All of the patients were mechanically ventilated with tidal volume 10 ml/kg, FIO2 50% and respiratory rate 12/min, I/E ratio 1/2 and peak flow 20/l/min and then the patient was placed in the lateral decubitus position and a longitudinal skin incision centered over the greater trochanter in the lateral position was done. The tractus iliotibialis and the gluteal aponeurotic fascia were divided on the line of the skin incision. The anterior part

of the gluteus medius and minimus insertion was incised down to the bone; prolonged distally through the vastus lateralis in a curved line to spare some tendinous tissue at the greater trochanter for reattachment. Then the anterior hip capsule was excised.

After removing the femoral head, the hip was gently flexed, adducted and internally rotated. The femoral canal was reamed with increasing sizes of the reamers. After cortical reaming was felt, broaches were placed precisely and the fit of the broach within the canal was assessed. Adequate axial and rotational stability was tested with no motion of the broach in the canal. Then the femoral stem trial was inserted. The precise size of the femoral stem was also tested to rotational and extraction forces.

A cement restrictor was inserted 2 cm below the estimated position of the stem tip. Poly-Methyl-Metha-Acrylate cement was introduced in a retrograde manner with a cement gun at low pressure and the Lubinus SP II+ Mega Kopf prosthesis (Waldemar Link GmbH & Co.KG, Hamburg, Germany) was inserted. After inserting the predetermined and measured femoral bipolar head, the hip was reduced and the stability of the hip joint was again tested.

#### Study Protocol

During surgery, all of the patients were catheterized with a radial artery catheter to assess MAP and ABG in these five time points: just before cementation, just after cementation (0<sup>th</sup>), 5 min (5<sup>th</sup>) and 10 min (10<sup>th</sup>) after cementation, and at the end of surgery (END). Also, SBP, DBP, heart rate, and any arrhythmia or cardiac arrest was noted. Intraoperative blood loss was calculated by the blood volume of suction devices, and the volume of blood was estimated in previously weighed sponges and drapes. After surgery we followed all patients for one year to identify late onset morbidity or mortality.

#### **Statistics**

All data were statistically analyzed using SPSS software package for windows ver. 19.0 (SPSS Inc., Chicago, IL, USA). Repeated measure analysis of variance (ANOVA), Fisher exact test, and chi-square test was used to evaluate the effects of bone cementation plus prosthesis insertion on systemic hemodynamics and blood gas parameters and *P*<0.001 was considered statistically significant.

#### Results

Seventy-two patients (33 females, 39 males; mean age: 66.8±7 years) were evaluated. Table 1 shows all of the patients' demographic features and intraoperative characteristics. Three fractures occurred during stem insertion, 12 cases showed arrhythmia during cementation, and there was no case of cardiac arrest.

All parameters changed during cementation with a significant depression in MAP, SBP, and DBP immediately after cementation. Mean heart rate rose until the  $5^{th}$  and then decreased dramatically with no bradycardia presentation and pH and base excess decreased significantly (P<0.001) with no changes in O2 saturation (P<0.001). Index changes during surgery are shown in

THE ARCHIVES OF BONE AND JOINT SURGERY. ABJS.MUMS.AC.IR VOLUME 2. NUMBER 3. SEPTEMBER 2014

ABG PARAMETERS IN HIP HEMIARTHROPLASTY

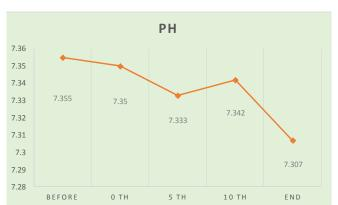

Figure 1. Changes in pH during cementation.

Table 2 and Figure 1-4.

During cementation, 12 cases showed arrhythmia with higher frequency in cases that had a previous history of myocardial infarction. One year after surgery, there was no reported cases of mortality and no late onset cardiovascular compromise.

#### **Discussion**

In arthroplasty procedures, bone cement is used to fill all small openings in the spongy skeleton and to fill all of the hollows on uneven surfaces (11). Hence, the cement strongly adheres to the surface of the prosthesis. Accurate bone cement mixing and precise application techniques are the foundation of successful outcomes, as they both increase the stability and the longevity of the prosthesis (12).

Bone cement has two different components: a white powder component (polymer) and a liquid component (monomer). The polymer component consists of bead-shaped particles with a diameter typically of 40 microns made of Poly-Methyl-Metha-Acrylate-copolymer (PMMA). The liquid component mainly contains the monomer Methyl-Metha-Acrylate (13). Table 3 shows the different components of the bone cement.

When the two components are mixed, the liquid monomer polymerizes around the powder particles to

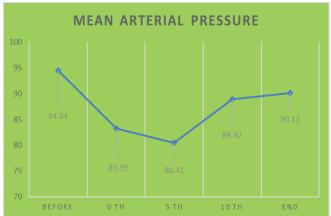

Figure 3. Changes in mean arterial pressure during cementation.

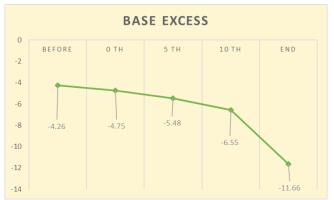

Figure 2. Changes in base Excess during cementation.

form hardened PMMA in an exothermic reaction. The end result is a soft, pliable, doughy material which then hardens into a cement-like PMMA complex (13).

Bone cement implantation syndrome (BCIS) is a well-recognized complex of sudden physiologic changes that occur within minutes of the implantation of PMMA bone cement to secure a prosthetic component into the femur (14).

The incidence of intraoperative mortality during cemented hip hemiarthroplasty is 0.11% with all death incidences occurring around the time of PMMA cementation (15).

There are several theories about the cause of BCIS which says that different components of PMMA are the main cause of BCIS manifestations. Some of these theories are: 1) The direct effect of the exothermic cement reaction; 2) Air or gas embolism caused by polymerization process; 3) Increase in intramedullary pressure resulting from the introduction of hot acrylic cement (this increase could force marrow and fat into the circulation, producing pulmonary emboli); and 4) Fat and debris from the femoral shaft emboli of the femoral canal during cement and implant insertion (16-18).

Cemented femoral technique has also been associated with a greater risk of fat embolization and hypotension. Christie et al. have shown that femoral hemiarthroplasty

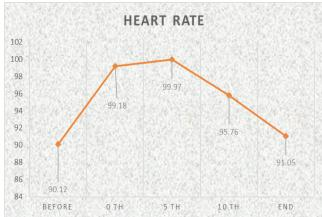

Figure 4. Changes in heart rate during cementation.

THE ARCHIVES OF BONE AND JOINT SURGERY. ABJS.MUMS.AC.IR VOLUME 2. NUMBER 3. SEPTEMBER 2014

ABG PARAMETERS IN HIP HEMIARTHROPLASTY

Table 2. Changes in cardiovascular indexes during cementation							
Parameters	Before	$0_{\mathrm{min}}$	$5_{min}$	$10_{ m min}$	END	P value	
02 Saturation (02 Sat)	98.17 ± 1.03	98.18 ± 0.92	98.27 ± 0.87	98.28 ± 0.81	98.46 ± 0.74	P> 0.001 (Non-significant)	
Partial Pressure of Carbon Dioxide (mmHg)	34.58 ± 3.29	36.01 ± 3.15	36.05 ± 3.19	34.18 ± 3.39	33.71 ± 3.30	P< 0.001 (Significant)	
Mean Arterial Pressure (mmHg)	94.44 ± 13.35	83.19 ± 14.19	80.41 ± 19.20	88.92 ± 12.28	90.12 ± 7.64	P< 0.001 (Significant)	
Systolic Blood Pressure (mmHg)	128.76 ± 18.03	118.60 ± 21.53	114.31 ± 25.76	119.29 ± 19.91	129.43 ± 12.10	P< 0.001 (Significant)	
Diastolic Blood Pressure (DBP)	82.18 ± 14.24	76.33 ± 15.25	70.05 ± 14.59	76.53 ± 14.90	77.68 ± 12.33	P< 0.001 (Significant)	
Heart Rate (min)	90.12 ± 10.47	99.18 ± 17.05	99.97 ± 16.96	95.76 ± 15.18	91.05 ± 13.67	P< 0.001 (Significant)	

Table 3. Components of bone cement				
Powder Component	Liquid Component			
Polymer Poly-Methyl-Metha-Acrylate/ copolymer (PMMA)	Monomer Methyl-Metha-Acrylate (MMA)			
Initiator Benzoyl Peroxide (BPO)	Accelerator N,N-Dimethyl-Para-Toluidine (DMPT) dimethyl-Para-Toluidine (DMpt)			
<i>Radio-Opacifier</i> Barium Sulphate (BaSO4) Zirconia (ZrO2)	<i>Stabilizer</i> Hydroquinone			
Antibiotics e.g., Gentamycin				

with cement fixation is associated with more frequent and more extensive thromboembolic cascades if cement is not used. Previous studies have shown that the cement may play an important role in mortality increase due to its possible risk of inducing cerebrovascular complications and cardiovascular events (19-21). For example, Clark et al. have also shown significant falls in cardiac output and stroke volume during cementation (22). Nevertheless, our study showed no cardiac arrest during surgery and no death at postoperative follow up times of 1 month, 3 months, and 1 year, indicating that the use of cement does not increase the aforementioned risks. In addition, our results showed no significant depression in O2 saturation. In 2010, Kotyra et al. studied hemodynamic changes during bone cementation for femoral neck fractures (23). They concluded that O2 saturation, pCo2 and PO2 levels did not show statistically significant changes during surgery, which was similar to our results. On the other hand, in our survey, cardiac arrhythmia occurred only in patients with a history of cardiovascular disease. All cardiovascular changes, including increase in heart rate and blood pressure, returned to normal level when surgery finished. Just the acidosis remained until the end of surgery in a level of pH, which was not a life threatening complication.

In 2012, Taylor et al. presented a randomized control

trial on hemiarthroplasty outcomes with and without cement (24). They concluded that in elderly patients who were treated with hemiarthroplasty for displaced femoral neck fracture, implant-related complication rates were significantly lower in the group treated with a cemented implant, and so better results were presented in this group. In 2013, Li et al. presented a metaanalysis study and concluded that compared with noncemented hemiarthroplasty, cemented hemiarthroplasty can attain less implant-related complications with no increased risk of mortality, cardiovascular and cerebrovascular complications, general complications, local complications, and reoperation rate in treating elderly patients with femoral neck fractures (25). Based on these studies and our results, displaced femoral neck fractures in elderly osteoporotic cases (70 years or older) without severe cardiopulmonary compromise and under strict observation of an anesthesia care team, cemented hemiarthroplasty can be a safe treatment method.

#### **Acknowledgements**

We would like to thank Mr. M. Haghiri-Limudahi for his critical reading of the manuscript and for his insightful suggestions.

Mehran Soleimanha MD Ahmad Reza Mirbolook MD Mohsen Mardani-Kivi MD Department of Orthopedics, Guilan University of Medical Science, Rasht, Iran

Abbas Sedighinejad MD Mohammad Haghighi MD Bahram Naderi Nabi MD GUMS Anesthesiology Research Center, Guilan University of Medical Science, Rasht, Iran

#### References

- 1. Bhandari M, Devereaux PJ, Tornetta P, Swiontkowski MF, Berry DJ, Haidukewych G, et al. Operative management of displaced femoral neck fractures in elderly patients. An international survey. J Bone Joint Surg Am. 2005; 87(9): 2122–30.
- 2. Ahn J, Man LX, Park S, Sodl JF, Esterhai JL. Systematic review of cemented and uncemented hemiarthroplasty outcomes for femoral neck fractures. Clin Orthop Relat Res. 2008; 466(10):2513-8.
- 3. Viberg B, Overgaard S, Lauritsen J, Ovensen O. Lower reoperation rate for cemented hemiarthroplasty than for uncemented hemiarthroplasty and internal fixation following femoral neck fracture. Acta Orthop. 2013; 84(3):254-9.
- Razuin R, Effat O, Shahidan MN, Shama DV, Miswan MF. Bone cement implantation syndrome. Malays J Pathol. 2013; 35(1):87-90.
- 5. Ono S, Kadoma Y, Morita S, Takakuda K. Development of new bone cement utilizing low toxicity monomers. J Med Dent Sci. 2008; 55:189-96.
- 6. Yamada T, Momwaki K, Shmroyama K, Ohtai T, Sakai A, Miki T, et al. High incidence of cardiorespiratory deterioration in patients receiving cemented hip hemiarthroplasty for femoral neck fracture. Masui. 2007; 56(7):810-6.
- 7. Clayer M, Bruckner J. Occult hypoxia after femoral neck fracture and elective hip surgery. Clin Orthop Relat Res. 2000; 370:265-71.
- 8. Pitto RP, Blunk J, Kossler M. Trans-esophageal echocardiography and clinical features of fat embolism during cemented total hip arthroplasty. A randomized study in patients with a femoral neck fracture. Arch Orthop Trauma Surg. 2000; 120:53-8.
- 9. Edmonds CR, Barbut D, Hager D, Sharrock NE. Intraoperative cerebral arterial embolization during total hip arthroplasty. Anesthesiology. 2000; 93:315-8.
- 10. Yli-Kyyny T, Ojanpera J, Venesmaa P, Kettunen J, miettnen H, Salo J, et al. Perioperative complications after cemented or uncemented hemiarthroplasty in hip fracture patients. Scand J Surg. 2013; 102(2):124-8.
- 11. Figved W, Opland V, Frihagen F, Jervidalo T, Madsen JE, Nordsletten L. Cemented versus Uncemented Hemiarthroplasty for Displaced Femoral Neck Fractures. Clin Orthop Relat Res. 2009; 467(9): 2426–35.
- 12. Dunne NJ, Orr JF. Curing characteristics of acrylic

- bone cement. J Mater Sci Mater Med. 2002; 13:17-22.
- 13. Magnan B, Bondi M, Maluta T, Samaila E, Schirru L, Dall'Oca C. Acrylic bone cement: current concept review. Musculoskelet Surg. 2013; 97(2):93-100.
- 14. Mudgalkar N, Ramesh KV. Bone cement implantation syndrome: A rare catastrophe. Anesthesia Essays and Researches. 2011; 5(2):240-2.
- 15. Morejon L, Mendizabal E, Delgado JA, Davidenko N, López-Dellamary F, Manriquez R, et al. Synthesis and characterization of Poly-methyl-metha-acrylate-styrene co-polymeric beads for bone cements. Latin American Applied Research. 2005; 35(3):175-82.
- 16. Burlingame B. Bone cement implantation syndrome. AORN J. 2009; 89(2): 399-400.
- 17. Byrick RJ. Cement implantation syndrome: a time limited embolic phenomenon. Can J Anaesth. 1997; 44(2):107-11.
- 18. Rothberg DL, Kubiak EN, Peters CL, Ranadall RL, Aoki SK. Reducing the risk of bone cement implantation syndrome during femoral arthroplasty. Orthopedics. 2013; 36(4): 463-7
- 19. Christie J, Burnett R, Potts HR, Pell AC. Echocardiography of Trans-atrial embolism during cemented and uncemented hemiarthroplasty of the hip. J Bone Joint Surg Br. 1994; 76(3):409–12.
- Sierra RJ, Timperley JA, Gie GA. Contemporary cementing technique and mortality during and after Exeter total hip arthroplasty. J Arthroplasty. 2009; 24(3):325-32.
- 21. Donaldson AJ, Thomson HE, Harper NJ, Kenny NW. Bone cement implantation syndrome. Br J Anaesth. 2009; 102(1):12-22.
- 22. Clark DI, Ahmed AB, Baxendale BR, Moran CG. Cardiac output during hemiarthroplasty of the hip. A prospective, controlled trial of cemented and uncemented prostheses. J Bone Joint Surg Br. 2001; 83(3):414-8.
- 23. Kotyra M, Houltz E, Ricksten SE. Pulmonary hemodynamics and right ventricular function during cemented hemiarthroplasty for femoral neck fracture. Acta Anaesthesiologica Scandinavica. 2010; 54(10):1210-6.
- 24. Taylor F, Wright M, Zhu M. Hemiarthroplasty of the hip with and without cement: a randomized clinical trial. J Bone Joint Surg Am. 2012; 94(7):577-83.
- 25. Li T, Zhuang Q, Weng X, Zhou L, Bian Y. Cemented versus uncemented hemiarthroplasty for femoral neck fractures in elderly patients: a meta-analysis. PloS One. 2013; 8(7):68903.